

# A case of overlap between eosinophilic fasciitis and generalized morphea

Shigeru Koizumi,<sup>1,2</sup> Kazuhiro Inafuku<sup>1</sup>

<sup>1</sup>Division of Dermatology, Kimitsu Chuo Hospital, Kisarazu; <sup>2</sup>Division of Dermatology, Asahi General Hospital, Asahi, Japan

Dear Editor,

Eosinophilic fasciitis (EF) is a rare connective tissue disease that presents as a cutaneous edema and skin sclerosis of the distal extremities.<sup>1-3</sup> Morphea is also a rare connective tissue disease but presents as a sclerotic plaque, typically unilateral on the trunk or proximal extremities. Generalized morphea, a variant of morphea, sporadically manifests as well-circumscribed sclerotic lesions on the trunk and/or extremities. EF often accompanies morphea. However, concurrent EF and generalized morphea are extremely rare. To the best of our knowledge, only eight cases have been reported in the literature.<sup>4,5</sup>

A 65-year-old man was referred to our hospital with lower extremities edema and skin sclerosis on the trunk that appeared

one month prior to the visit. He had a medical history of diabetes mellitus, hyperlipidemia, and spinal canal stenosis. Physical examination revealed skin sclerosis, irregularly shaped erythematous patches, and plaques with symmetrical gloss on the mid-front chest and bilateral thorax, lumbar region, and buttocks. The bilateral lumbar regions had a bottleneck shape due to the skin sclerosis. The region from the thighs to the foot dorsum on both legs presented with edema, partial skin sclerosis, and a rash. Moreover, the ankle has a limited range of motion. Mild skin sclerosis was observed in the brachium bilaterally. No significant findings were observed in the face, neck, forearms, hands, or fingers. He had no history of excessive exertion or physical trauma prior to the onset of symptoms. No Raynaud's symptoms, enlarged/giant capillaries, or capillary microhemorrhage in the eponychium were identified. Laboratory data revealed high levels of eosinophils (20.5%), erythrocyte sedimentation rate (47 mm/h), C-reactive protein

Correspondence: Shigeru Koizumi, Division of Dermatology, Kimitsu Chuo Hospital, Kisarazu, 1010, Sakurai, Kisarazu-shi, Chiba, 292-8535 Japan.

Tel.: +81.438361071 - Fax: +81.438375990.

E-mail: shigebbluelife@gmail.com

Contributions: SK, contributed to the diagnosis, workup, and manuscript writing; KI, helped with manuscript writing. All the authors approved the final version to be published.

Acknowledgments: we would like to thank Editage (www.editage.com) for English language editing.

Conflict of interest: the authors declare no potential conflict of interest.

Funding: none.

Consent for publication: the authors certify that they have obtained the appropriate patient consent form. In the form, the patient gave his consent for the images and other clinical information to be reported in the journal. The patient understands that his name and initial will not be published and due efforts will be made to conceal the identity, but anonymity cannot be guaranteed.

Received: 14 July 2023.

Accepted: 9 August 2023.

This work is licensed under a Creative Commons Attribution-NonCommercial 4.0 International License (CC BY-NC 4.0).

©Copyright: the Author(s), 2024

Licensee PAGEPress, Italy

Dermatology Reports 2024; 16:9802

doi:10.4081/dr.2023.9802

*Publisher's note: all claims expressed in this article are solely those of the authors and do not necessarily represent those of their affiliated organizations, or those of the publisher, the editors and the reviewers. Any product that may be evaluated in this article or claim that may be made by its manufacturer is not guaranteed or endorsed by the publisher.*



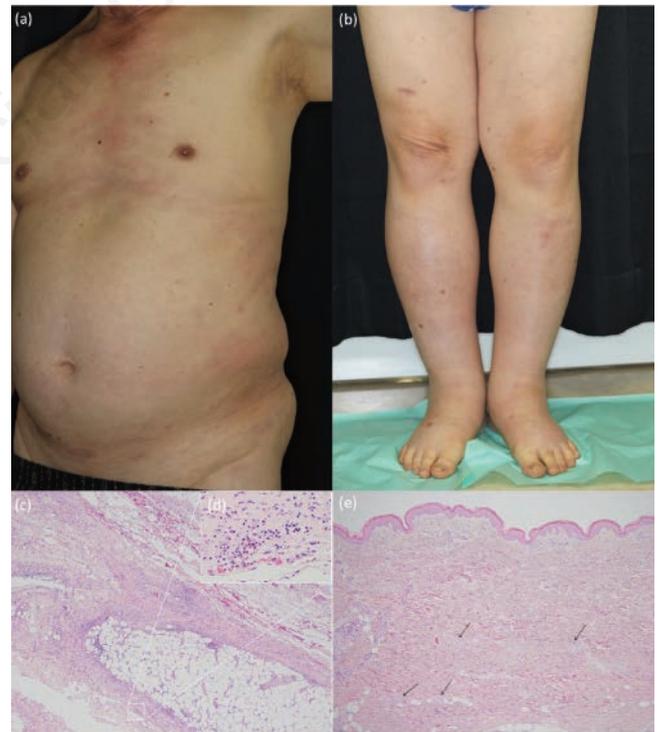

**Figure 1.** **a)** Skin sclerosis and irregularly shaped erythematous patches or plaques with gloss symmetrically observed on the mid-front chest, lateral thorax, and lumbar region. The lateral lumbar region appeared bottleneck-shaped due to the skin sclerosis; **b)** the region from the thighs to foot dorsum of both legs presented edema with partial skin sclerosis and rash; **c, d)** a skin biopsy of the left thigh revealed widening of the septa in subcutis and thickened fascia with fibrosis, edema and infiltration of eosinophils, lymphocytes, and plasma cells; **e)** the skin biopsy of the erythematous plaque with skin sclerosis in the left lateral lumbar revealed thickened collagen bundles. The arrows indicate atrophy of sweat glands in the reticular dermis.

(4.4 mg/dL), and soluble interleukin-2 receptor (5080 IU/mL). Anti-nuclear, anti-centromere, and anti-Scl-70 antibodies were all within the normal limits. Magnetic resonance imaging of the thigh and lower extremities revealed thickened fascia with hyperintensity on short-term inversion recovery sequences. Histopathological evaluation of a sclerotic lesion from the left thigh revealed subcutis septal widening and a thickened fascia with fibrosis, edema, and infiltration of eosinophils, lymphocytes, and plasma cells, consistent with EF (Figure 1a-b). Skin biopsy from an erythematous sclerotic plaque on the left lateral lumbar region revealed thickened collagen bundles and sweat gland atrophy in the reticular dermis, consistent with morphea (Figure 1c). The patient's symptoms gradually improved after oral treatment with 40 mg/day of prednisolone.

In EF, typical histopathological findings include thickening and fibrosis of the fascia, with infiltration of eosinophils, lymphocytes, and plasma cells. The inflammation and fibrosis extend to the subcutaneous tissue and dermis with EF progression. Fibrosis in morphea occurs mainly in the reticular dermis and, in advanced cases, extends to the subcutaneous tissues or fascia. Both EF and morphea present with fibrosis and can be differentiated by the depth of skin involvement. Therefore, they may represent the same spectrum of scleroderma-like diseases.<sup>1-3</sup> Moreover, 30% of EF patients present with morphea.<sup>1-3</sup> Patients with EF and associated morphea are more refractory to treatment than those without morphea.<sup>6</sup> Therefore, if EF is suspected, a detailed physical exam-

ination of the entire body and a histopathological examination are recommended for prognosis considering generalized morphea.

---

## References

1. Wlodek C, Korendowych E, McHugh N, Lovell CR. Morphea profunda and its relationship to eosinophilic fasciitis. *Clin Exp Dermatol* 2018;43:306-10.
2. Onajin O, Wieland CN, Peters MS, et al. Clinicopathologic and immunophenotypic features of eosinophilic fasciitis and morphea profunda: A comparative study of 27 cases. *J Am Acad Dermatol* 2018;78:121-8.
3. Mertens JS, Seyger MMB, Thurlings RM, et al. Morphea and eosinophilic fasciitis: An update. *Am J Clin Dermatol* 2017;18:491-512.
4. Alexanian C, Cheng M, Kiuru M, et al. Eosinophilic fasciitis presenting as a unilateral, solitary plaque. *Dermatol Online J* 2019;25:8.
5. Watanabe Y, Yamamoto M, Yamamoto T. A case of eosinophilic fasciitis and generalized morphea overlap. *Dermatol Online J* 2020;26:2.
6. Lakhanpal S, Ginsburg WW, Michet CJ, et al. Eosinophilic fasciitis: Clinical spectrum and therapeutic response in 52 cases. *Semin Arthritis Rheum* 1988;17:221-31.